# Anatomy panels attached LAB (4)

# Anatomy of the Pituitary Gland



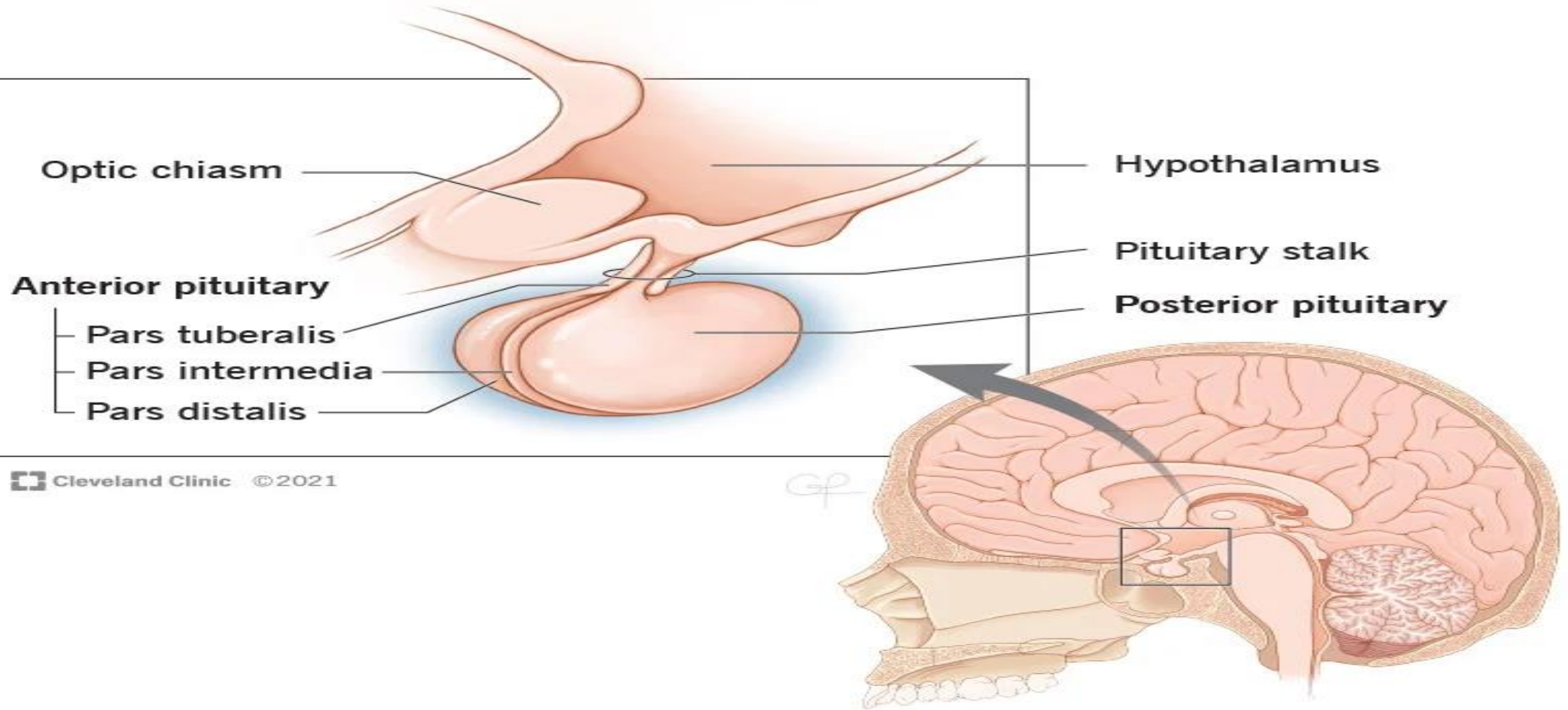

# Hypothalamus



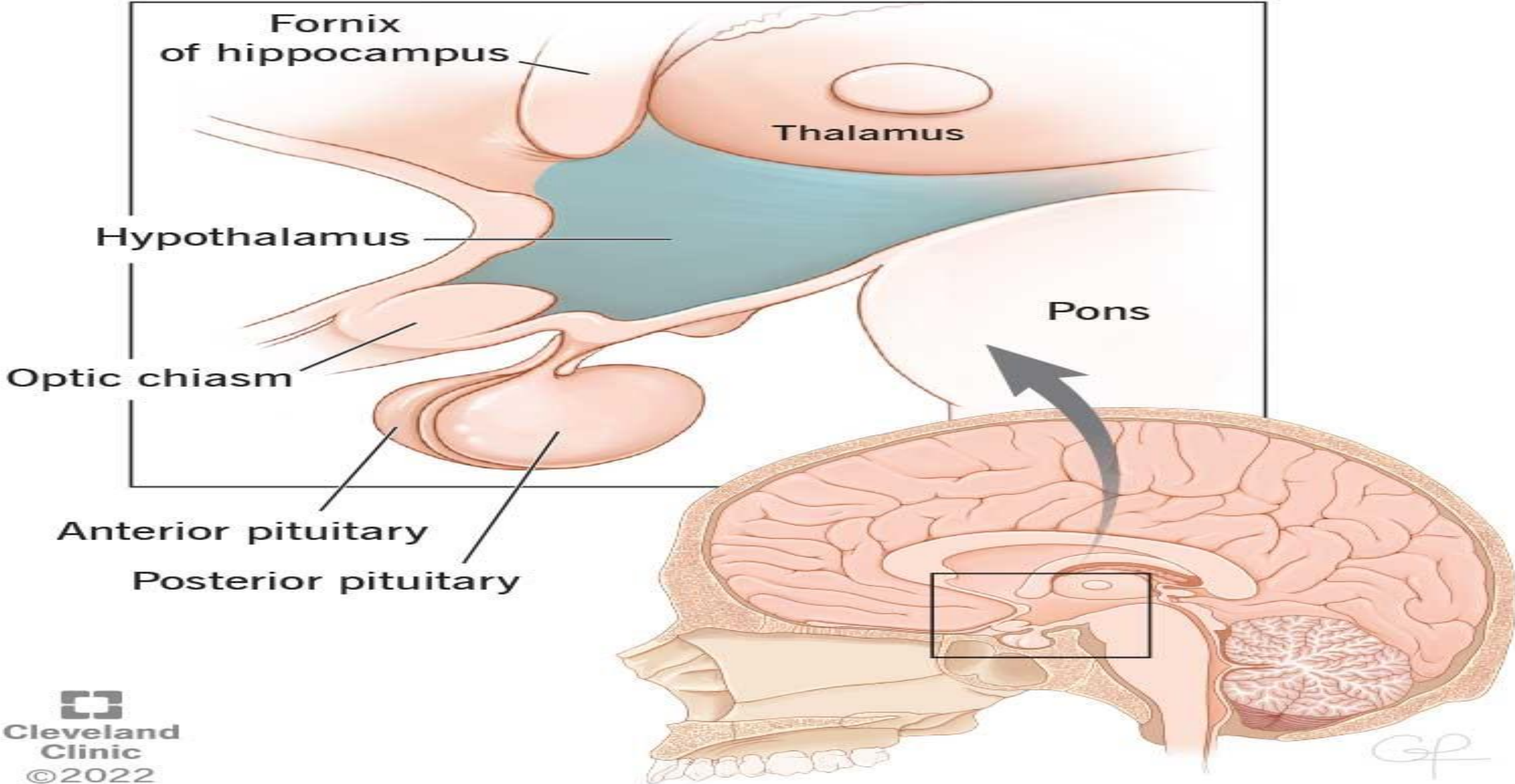

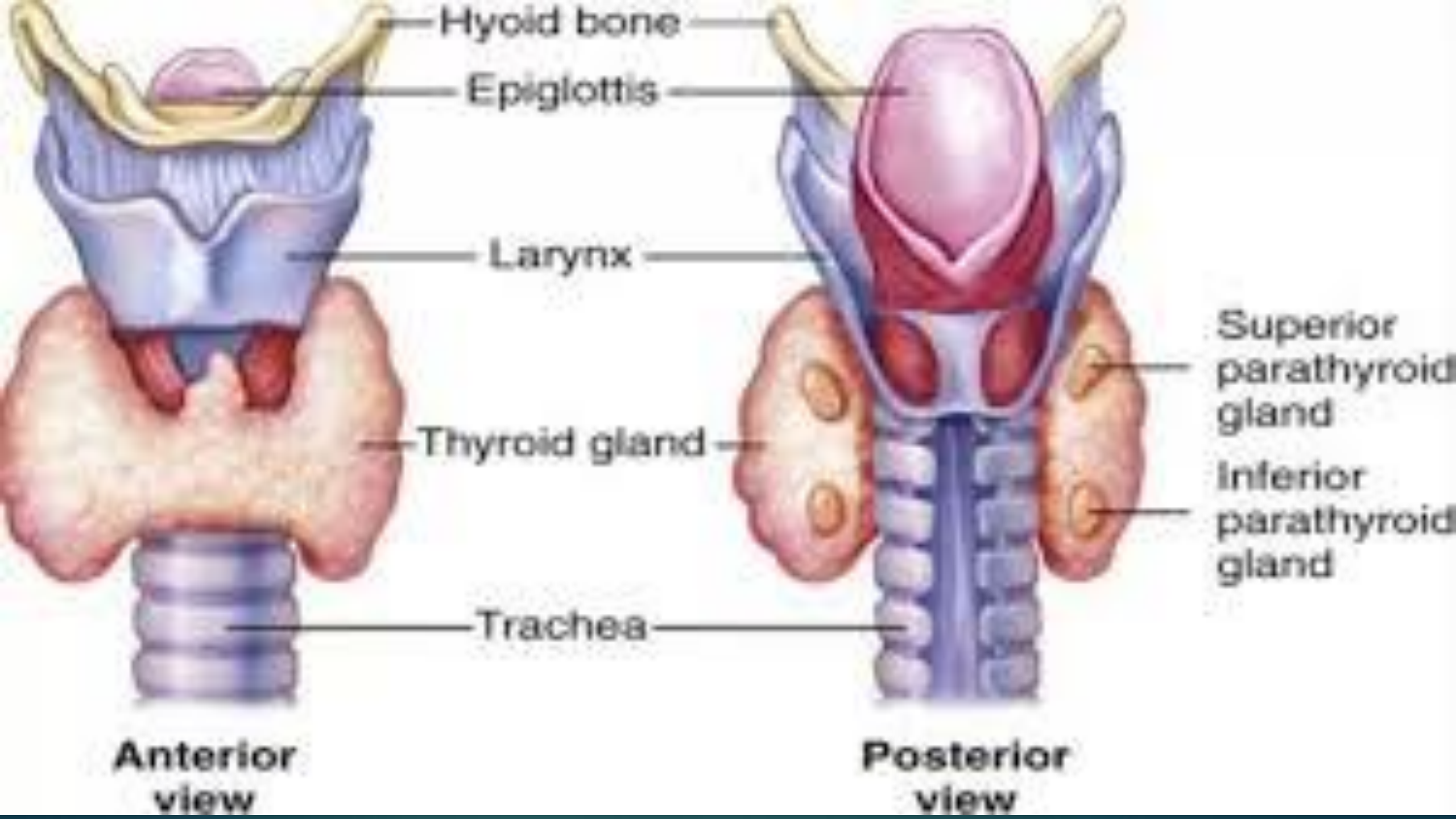

# THE THYMUS GLAND

Front view



Structure



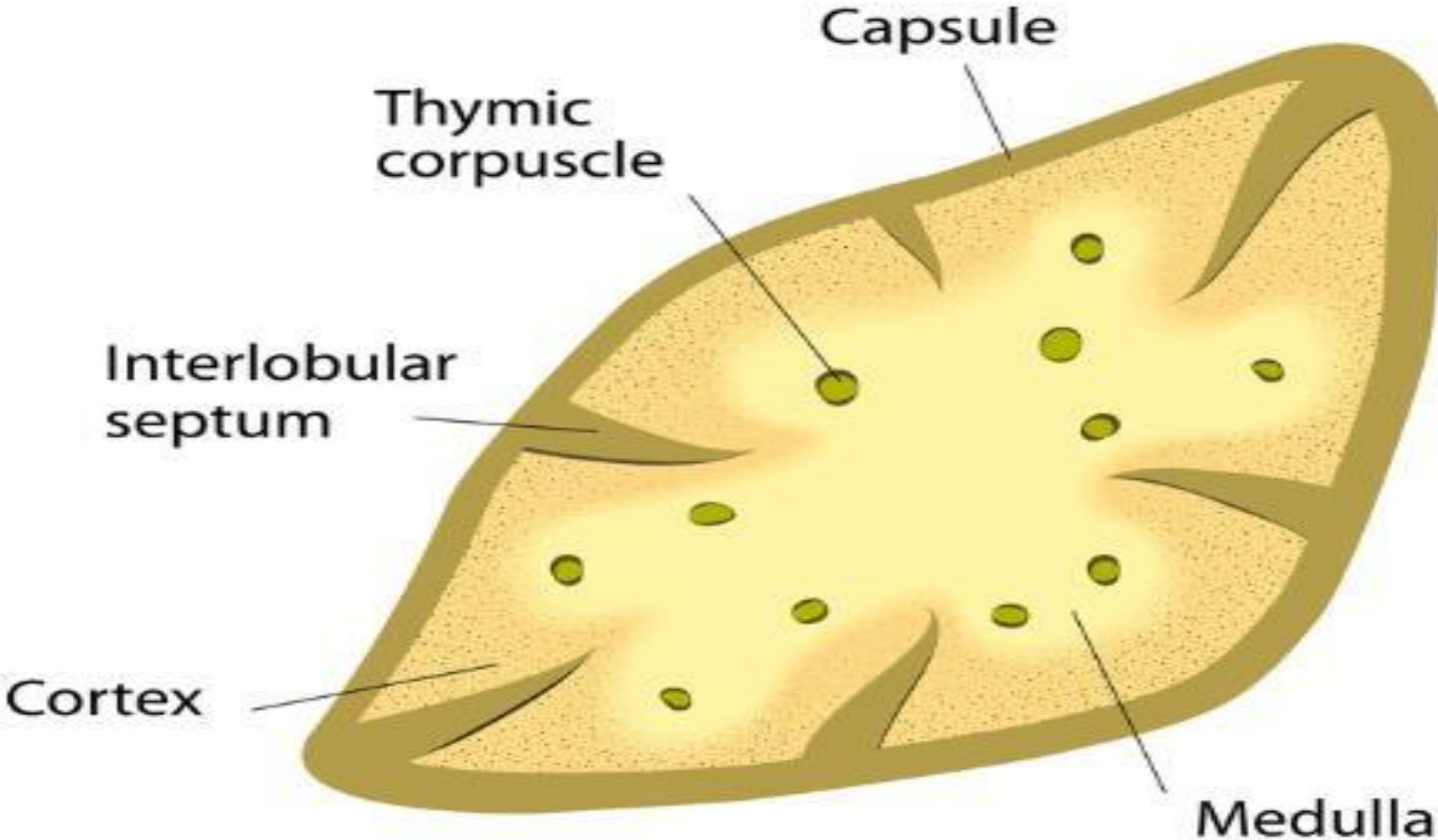

# ADRENAL GLAND



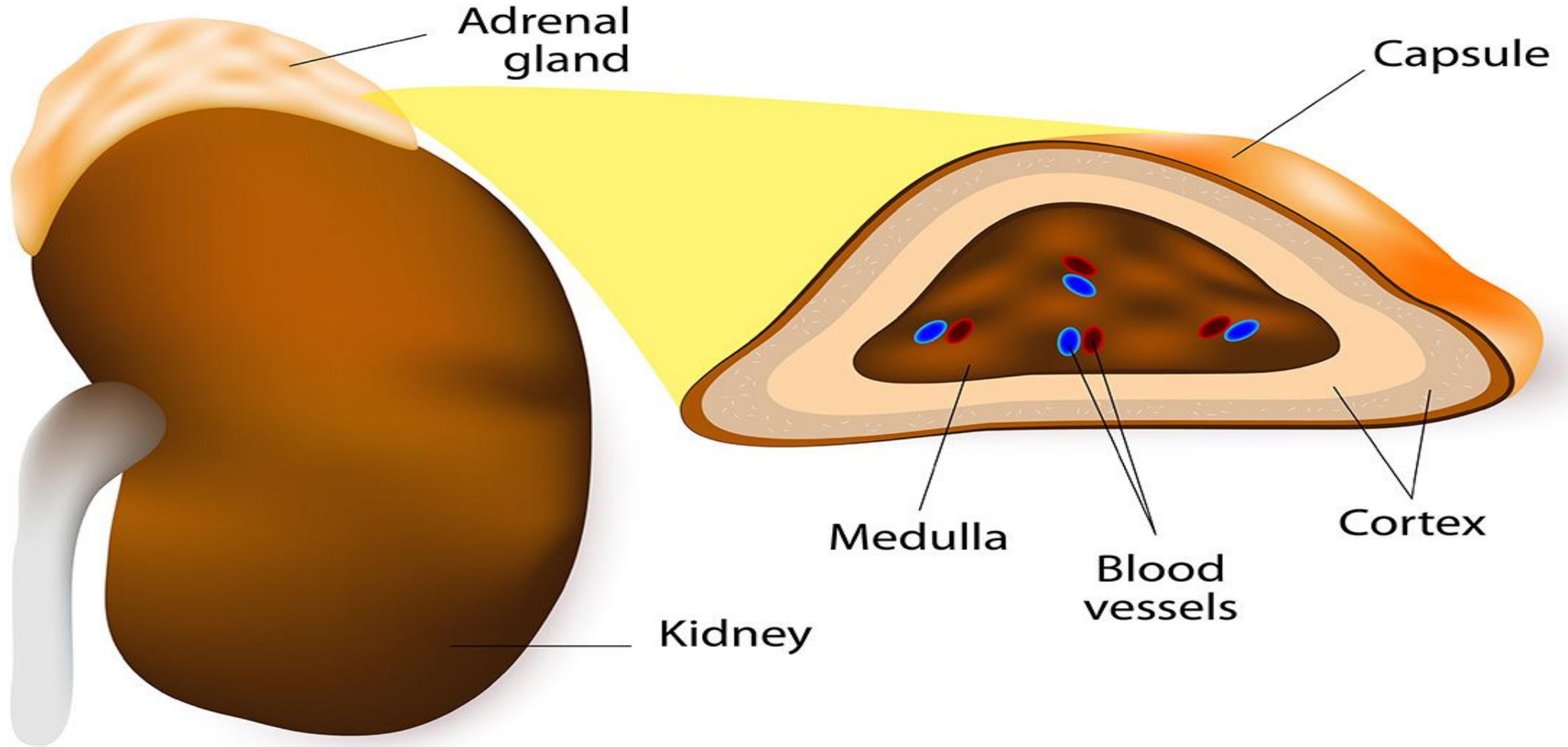

# Ovaries



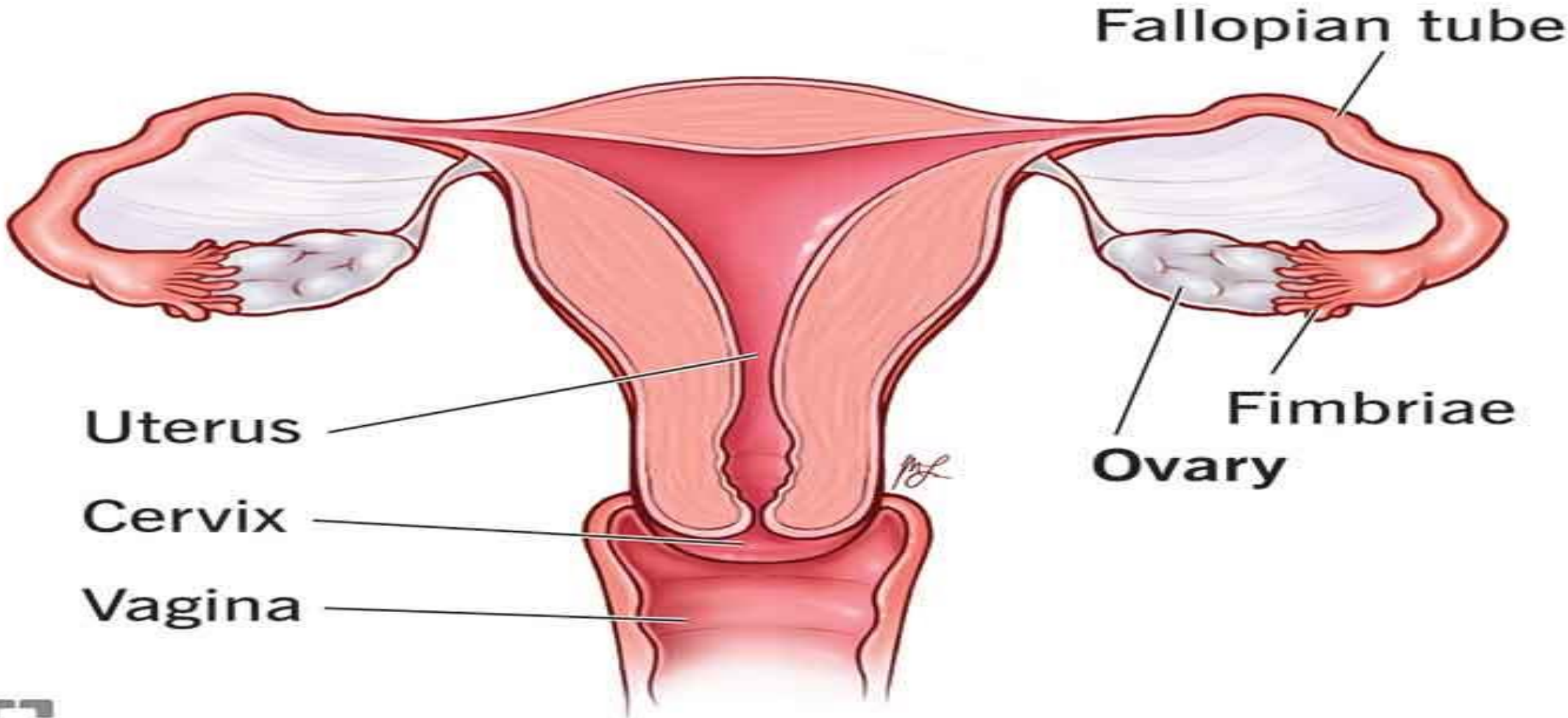

Uterus

Cervix

Vagina

Fallopian tube

Fimbriae

Ovary

# Testis

