

Anatomy of Female Reproductive System

- In women, the pelvic cavity contains most of the reproductive tract.
- In both sexes, the reproductive system consists of primary and secondary sex organs, or genitalia. The primary sex organs or gonads are the organs that produce gametes. The secondary sex organs are organs other than gonads that are reallopian tube necessary for reproduction.

External sexual organs:

Vulva

Mammary glands

• Internal structures and organs: Ovaries

Oviducts

Uterus

Vagina

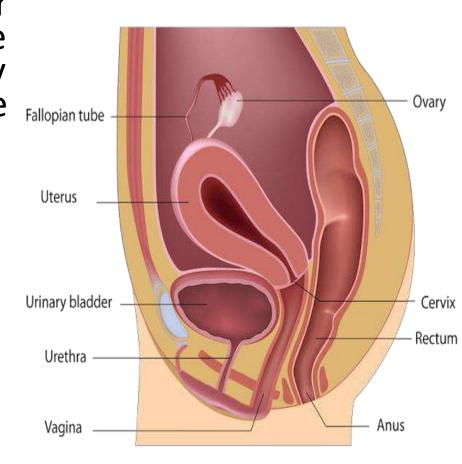

Anatomy of ovary

The ovaries are paired, oval bodies about 3 to 4 cm • in length.

The ovary has 3 components: •

Surface: The surface layer of the ovary is formed by simple cuboidal epithelium, known as germinal epithelium.

Cortex: The cortex (outer part) of the ovary is largely comprised of a connective tissue stroma. It supports thousands of follicles. Each primordial follicle contains an oocyte surrounded by a single layer of follicular cells.

Medulla: The medulla (inner part) is composed of supporting stroma and contains a rich neurovascular network which enters the hilum of ovary from the mesovarium.

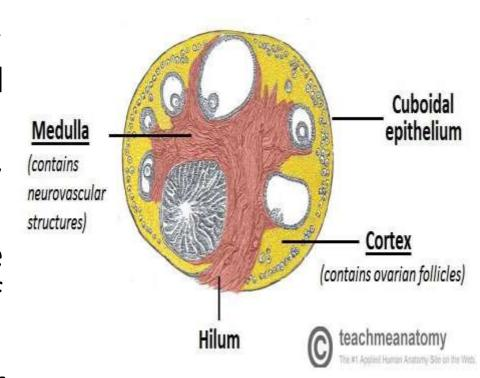

Anatomy of ovary

- Several ligaments hold the ovaries in place:
- The broad ligament is the largest of the ligaments. It is also attached to the uterine tubes and the uterus.
- The suspensory ligament holds the upper end of the ovary to the pelvic wall.
- The ovarian ligament attaches the lower end of the ovary to the Ligament uterus.

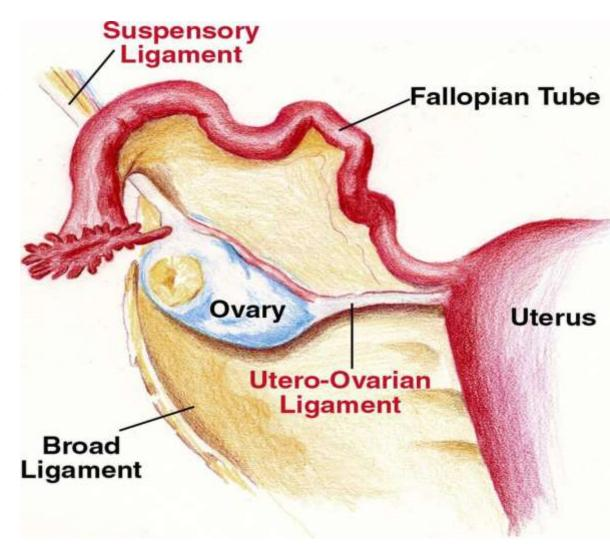

The function of ovaries

There are two major functions:

-1 Oogenesis (eggs formation)

• 2-Hormones secretion (estrogen

and progesterone)

Their location: The ovaries lie in shallow depressions, one on each side of the upper pelvic cavity.

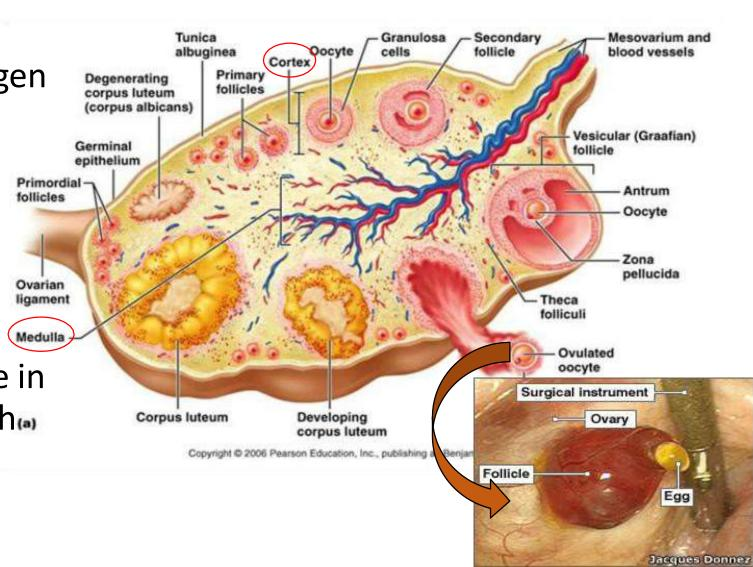

Oogenesis synchronizes with folliculogenesis

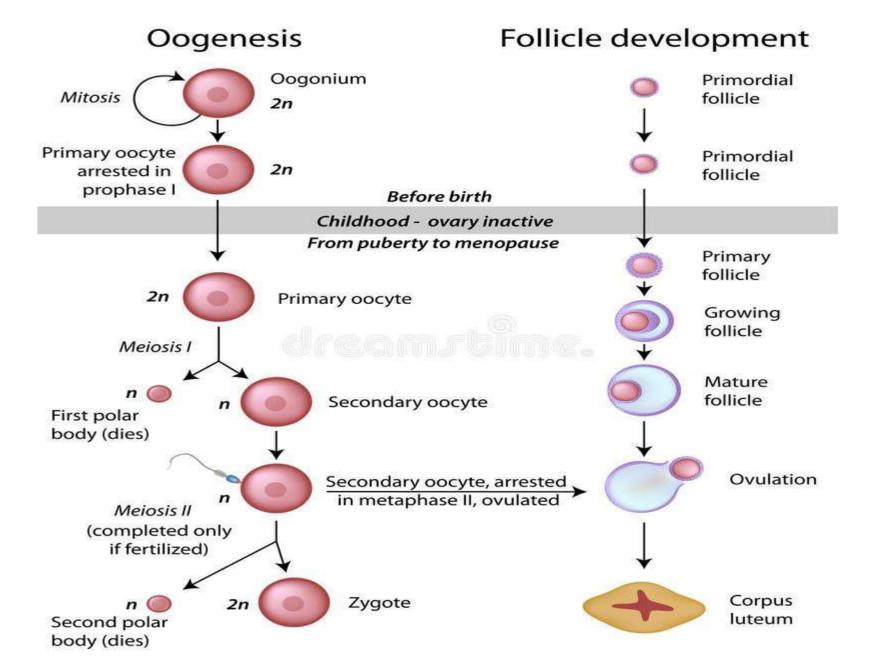

The function of fallopian tube

• When an egg leaves an ovary, it is usually swept into a uterine (fallopian) tube by the combined action of the fimbriae and the beating of cilia that line the uterine tube. Once in the uterine tube, the egg is propelled slowly toward the uterus by action of the cilia and by muscular contractions in the wall of the uterine tubes.

• Fertilization usually takes place in the uterine tube. The developing embryo normally arrives at the uterus several days later, and then

implantation

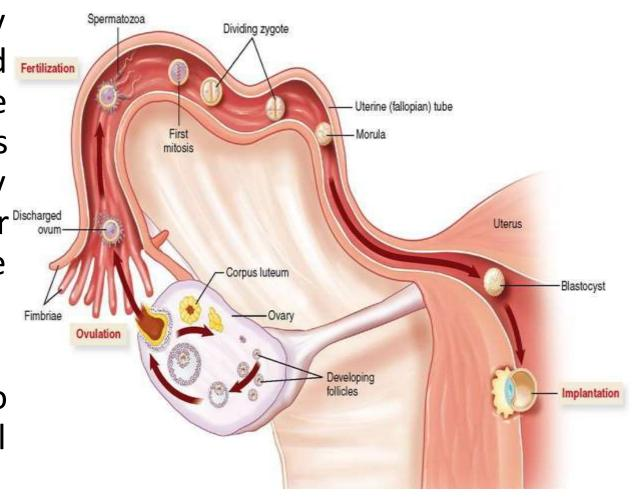

Anatomy of uterine tubes

The uterine tube, also called fallopian tube or oviduct. It is a ciliated canal about 10 cm long.

The tube has 4 segments:

1-Infundibulum is a trumpet-shaped with finger-like projections called fimbriae.

2-Ampulla is the middle and longest part.

3-Isthmus is a narrow segment.

4-Interstitial portion is the narrower near the uterus.

Their location: They extend from the uterus to the ovaries laterally on each side toward the pelvic wall to open near the ovary.

They are enclosed in the mesosalpinx, which is the superior margin of the broad ligament.

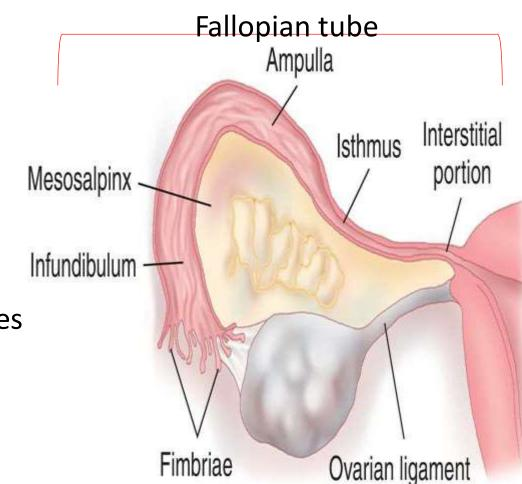

Anatomy of uterus

• The uterus is a hollow, thick-walled muscular organ about the size and shape of an inverted pear, and opens into the roof of the vagina.

 The uterus is approximately 5 cm wide in its usual state but is capable of stretching to over 30 cm to accommodate the growing baby.

The uterus has three sections:

• The fundus is the region superior to the entrance of the uterine tubes.

- The body of the uterus is the major region.
- The cervix is the narrow end of the uterus that projects into the vagina. A cervical orifice leads to the lumen of the vagina.

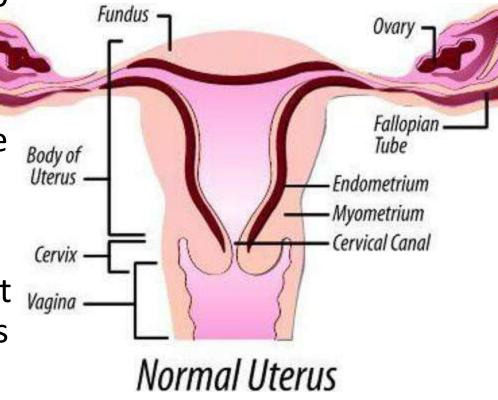

Anatomy of uterus
The uterus is composed of 3 layers:

Perimetrium = Visceral peritoneum

Myometrium = Muscle layers

Endometrium = Inner mucous lining

- The lumen of the uterus is roughly triangular, with its two upper corners opening into the uterine tubes.
- The lumen communicates with the vagina by way of a narrow passage through the cervix called the cervical canal. The superior opening of this canal into the body of the uterus is the internal os, and its opening into the vagina is the external os.

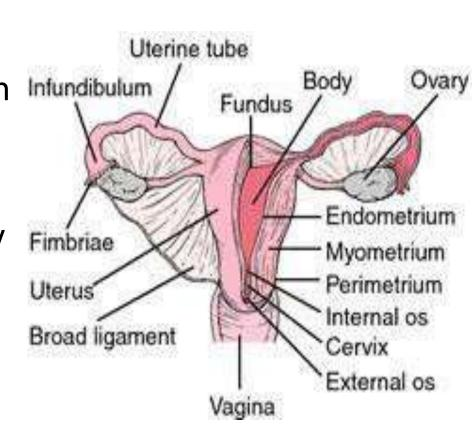

The function of uterus

• It receives egg from oviduct.

• It holds embryo and fetus during development, if the fertilization is occurred.

The • of osition uteratu positioned m

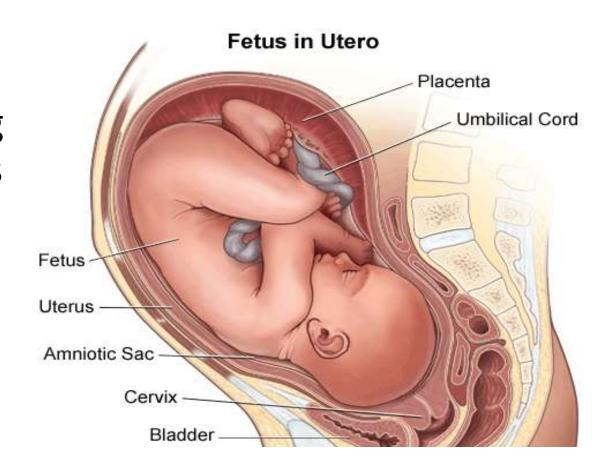

Anatomy of vagina

- The vagina is a tube about 8 to 10 cm long.
- The vagina extends slightly beyond the cervix and forms blind spaces called fornices surrounding it. The cervix enters the vagina nearly at a right angle.
- The mucosal lining of the vagina lies in folds that extend when the fibromuscular wall stretches.
- The vaginal wall is thin but very distensible. It consists of an outer adventitia, a middle muscularis, and an inner mucosa.
- The vagina opens in the external genital organs which are known collectively as the vulva.
- Its location: The vagina tilts posteriorly between the urethra and rectum; the urethra is bound to its anterior wall.

